**Journal of American Science** 

Websites: http://www.jofamericanscience.org http://www.sciencepub.net

Emails: editor@sciencepub.net sciencepub@gmail.com



# Effect of Neem extract on multidrug resistant Escherichia coli isolated from broiler chickens

Amal Said Abdel Salam ElOksh<sup>1</sup>, Mervat Abdelbadie Mohamed Ayoub<sup>2</sup>, Heba Salah El deen Soliman Salem<sup>3</sup>, Maha Mohammed El Alem<sup>2</sup>, Soad Ahmed Mekawy<sup>4</sup>, Shaimaa Hassan Shaltot<sup>5</sup>

<sup>1</sup> Biotechnology Department, RLQP, AHRI, Sharkia Branch, ARC, Egypt
<sup>2</sup> Pathology Department, AHRI, Zagazig Branch, ARC, Egypt
<sup>3</sup> Bacteriology Department, AHRI, Zagazig Branch, ARC, Egypt
<sup>4</sup> Clinical pathology Department, AHRI, Zagazig Branch, ARC, Egypt
<sup>5</sup> Bacteriology Department, RLQP, AHRI, Dokki Branch, ARC, Egypt
<sup>c</sup> Corresponding Author: <u>Saidamal19@yahoo.com</u>

Abstract: The goal of this work was to focus on the efficacy of aqueous extract of 10% Neem leaves against colibacillosis, two hundred broiler chickens samples were collected from different localities of El-Sharkia governorate, Egypt, (52%) were positive for *E.coli*. The highest incidence was  $O_6$  (23%), while  $O_{119}$ ,  $O_2$  and  $O_{146}$ were (15.4%). Disk diffusion method showed variable range of antibiotic resistance which revealed high prevalence of multidrug resistance phenotypes among isolates. Studying genotypic attributes of isolates using PCR, all tested E.coli isolates were positive for virulence genes (phoA and iss) (100%), while (iroN and ompT) (80%), in addition, blaCTX-M antibiotic resistance gene was shown positive 100% in all MDR E.coli, while (aadAI and qnrS) (90%), (ermB and tetA) (80%) and (sull) (70%). The isolated APEC  $O_{119}$  0.5 ml (1.0 × 10<sup>8</sup> CFU) used to induce an organized experimental study on eighty, one day old chicks, the clinical sings and the postmortem lesions were recorded, also histopathological, hematological and biochemical examination were be performed. The hematological results revealed macrocytic normochromic anemia, leukocytosis, heterophilia, monocytosis and lymphopenia in infected group, biochemical results revealed the increase alteration in liver and kidney function tests, antioxidant, anti-inflammatory marker, immunoglobulins IgA and IgM, while prophylaxis in group E ameliorate that occurred in all examined parameters. The study suggest that using 10% Neem leaves extract as a prophylaxis in addition to amoxicillin ameliorate the alteration in hematological, biochemical, inflammatory markers, antioxidant, immunoglobulin's and histopathological changes of all examined organ in infected broilers by E.coli.

[Amal Said Abdel Salam ElOksh, Mervat Abdelbadie Mohamed Ayoub, Heba Salah El deen Soliman Salem, Maha Mohammed El Alem, Soad Ahmed Mekawy, Shaimaa Hassan Shaltot. **Effect of** *Neem* extract on multidrug resistant *Escherichia coli* isolated from broiler chickens Am Sci 2022;18(5):69-89]. ISSN 1545-1003 (print); ISSN 2375-7264 (online).<u>http://www.jofamericanscience.org\_10.doi:10.7537/marsjas180522.10</u>.

**Keywords:** Colibacillosis - Antibacterial – Broiler chicken- Hematology – *Neem* extract- multidrug Resistant *E.coli* –Virulence gene- Resistant gene- Histopathology.

#### 1. Introduction

Colibacillosis caused by Avian pathogenic *E. coli* (APEC) is the most serious diseases affecting poultry production in Egypt which is an important cause of economic loss in poultry industry due to high mortality and decreased feed conversion (**Barnes** *et al.*, 2008), also there is increasing evidence suggesting that APEC is a zoonotic pathogen (**Rodriguez** *et al.*,2005).The global incidence of food born infections has markedly increased especially in developing countries with poor hygiene and sanitation. *Eschetrichia coli* is the major causes of outbreaks of food borne diseases with significant mortality rate among the young and elderly (Ahmed and Shimamoto, 2014). *Eschetrichia coli* is one of the most important etiologic agents of enteritis, respiratory disease, septicemia, swollen head syndrome (Barnes *et al.*, 2008).

Antibiotics act as inhibition and killing the growth of bacteria, so it was used for controlling bacterial infections. Indiscriminate and long use of antibiotics leads to increase antibiotic resistance in bacteria, also decrease the number of beneficial gut microbiota in poultry (**Diarra and Malouin, 2014**). Excessive use of antibiotics results residues in

poultry meat which affect consumer's health (Mehdi et al.,2018).

Hence, rapid identification of pathogenic *E. coli* strains and molecular detection of their resistance and virulence genes allow rapid diagnosis of pathogenic *E. coli* strains and understand their genetic and pathogenic relatedness, in order to improve diagnostic protocol (Oswald *et al.*,2000 and Tetsuo *et al.*,2011).

Increasing failures in antibiotic therapy which exhibited by microbial pathogens has screened of several medicinal plants for their potential antimicrobial activity (Scazzocchio et al., 2001). Recently, several efforts have been directed to control infectious diseases by use of herbal medicine which have ecologically safe and fewer side effects. Neem (Azadirachta indica) is one of well-known for its medicinal properties (Nayaka et al., 2013), belongs to family Meliaceae which is evergreen tree of potential medicinal value (Wafaa et al., 2007). Neem is the most useful traditional medicine which act as source of many therapeutic agents in the tropical and semi-tropical countries (Landy et al.,2011), also it acts as a growth promoter improve performance, hematological parameters and immune response in broilers (Jawad et al., 2013). The industrial and medicinal uses of Neem tree have been reviewed (Schmutter, 1995).

**Therefore**, the present study was undertaken to study the biochemical, immunological, antioxidants, antibacterial and pathological effects of experimentally infected multidrug resistant APEC on 1-day-old chicks supplemented with *Neem* leaves extract with focusing a highlight on virulence and resistant genes of *E.coli* isolates by PCR.

#### 2. Materials and Methods

#### 2.1. Samples' collection.

Two hundred samples were collected from different localities of Sharkia province in Egypt, diseased and freshly dead broiler chickens (4 to 6 weeks) which suffer from depression, off food, ruffled feather, dropping of wings and diarrhea. Specimens of liver, heart, lung and spleen of diseased chickens were collected aseptically in sterile separate plastic bags, pooled, labeled and submitted in ice box to the Reference Laboratory of Veterinary Quality Control of Poultry Production (RLQP) from February to July 2021.

#### 2.2. Bacterial isolation and identification. 2.2.1. Bacterial examination

Isolation of *E. coli* was carried out according to (Lee *et al.*,2008), *E. coli* suspected colonies were confirmed biochemically following (MacFaddin , 2000) tests . 2.2.2. Serotyping of E. coli isolates

The Serotyping of E. coli isolates was applied in the Reference Laboratory for Veterinary Quality Control of Poultry Production, according to (Ewing, 1986), by using slide agglutination technique with commercially available polyvalent and monovalent anti *E.coli* O and K sera (Test Sera Enteroclon, Anti –Coli, SIFIN Berlin, Germany).

## 2.3. Antimicrobial susceptibility testing.

Phenotypic antibiotic susceptibility pattern was studied using six antibiotic groups, using most frequent ten chemotherapeutic agents representing in the field which performed by antibiotic disk diffusion method and the results were interpreted according to the criteria recommended (CLSI,2017) for antimicrobial susceptibility testing.

## 2.4. Conventional PCR technique. DNA extraction and PCR amplification:

DNA was extracted according to QIAamp DNA mini kit instructions from isolates, details oligonucleotide primer which supplied from Metabion (Germany) and PCR conditions are listed in table 1. PCR reaction (25 µl) contained 12.5 µl of EmeraldAmp GT PCR Master Mix (Takara, Japan), 1 µl of 20 pmol concentration of each primer, 4.5 µl of water, and 6 µl of the DNA template. PCR reactions were performed in Applied Biosystems 2720 Thermal Cycler. Each PCR product was loaded in a separate well in 1.5% agarose gel, then photographed analyzed and using а gel documentation system (Alpha Innotech, Biometra, Germany) through its computer software.

Target gene	Function of target gene	Primers sequences	Amplified segment (bp)	Reference
phoA	Conserved virulence gene	CGATTCTGGAAATGGCAAAAG	720	(Hu <i>et al.</i> , 2011)
	gene	CGTGATCAGCGGTGACTATGAC		2011)
<i>iro</i> N	Iron acquisition virulence gene	TCGCTAACTGATCCTATG	847	(Ewers <i>et al.</i> , 2007)
	vir ulence gene	CTGCACTGGAAGAACTGTTCT		un, 2007)
ompT	Outer membrane protein virulence gene	AGCTATCGCGATTGCAGTG	919	(Ewers <i>et al.</i> ,2007)
	protein vir mente gene	GGTGTTGCCAGTAACCGG		<i>u</i> .,2007)
iss	Increased serum	ATGTTATTTTCTGCCGCTCTG	266	(Yaguchi <i>e</i> <i>al.</i> , 2007)
	survival virulence gene	CTATTGTGAGCAATATACCC		<i>ai.</i> , 2007)
aadA1	Aminoglycosides	TGATTTGCTGGTTACGGTGAC	284	(Sabarinat
	resistant gene	CGCTATGTTCTCTTGCTTTTG		h <i>et al.,</i> 2011)
tetA	Tetracycline resistant	CCTTATCATGCCAGTCTTGC	576	(Sabarinat h <i>et</i>
	gene	ACTGCCGTTTTTTCGCC		al.,2011)
<i>sul</i> I	Trimethoprime sulfamethoxazole	CGGCGTGGGCTACCTGAACG	433	(Ibekwe <i>et al.</i> , 2011)
	resistant gene	GCCGATCGCGTGAAGTTCCG		<i>u</i> ., 2011)
blaCTX-	β-Lactams	ATG TGC AGY ACC AGT AAR GTK ATG GC	593	(Archamba ult <i>et al</i> .,
M	resistant gene	TGG GTR AAR TAR GTS ACC AGA AYC AGC GG		2006)
qnrS	Quinolones resistant	ACGACATTCGTCAACTGCAA	417	(Robicsek
	gene	TAAATTGGCACCCTGTAGGC		<i>et al.</i> ,2006)
ermB	Macrolides resistant	CATTTAACGACGAAACTGGC	425	(Schlegelov
	gene	GGAACATCTGTGGTATGGCG		a <i>et</i> al.,2008)

## Table 1: Primers sequences and amplicon sizes of target genes.

# 2.4. Experimental design.

A strategy adopted by experimental application of *Neem* leaves extracts (NLE) for prevention and treatment of colibacillosis on one day old SPF chicks and evaluation of morbidity and mortality rates ,pathological changes on infected of chicks in addition to measuring and evaluation of different haematological parameters, clinic pathological and immune response on infected chicks. Eighty-one day-old SPF chicks reared in animal house under strict hygienic conditions, feed and water, these chicks were divided into five groups (A, B, C, D and E) containing 16 birds each group, more bacteriological, histopathological and hematological studies were done after induction of the infection (Table 2).

## Ethical approval

The experimental study was done according to an approved protocol by the Ethical Committee of the Animal Health Research Institute(AHRI),ARC, Ministry of Agriculture, Giza, Egypt.

	bacterial			
resistant	E.coli O <sub>119</sub>	with co	ncentration	$1.0 \times 10^{8}$
CFU/ 0.5	ml orally at 5	<sup>5th</sup> day (Ib	rahim, 201	12).

Group	No. of experimental chicks	Treatment
Group (A)	16	Control negative
Group (B)	16	Control positive Infected bacterial strain (pervious dose)
Group (C)	16	10% Neem leaves extract in water at (1 <sup>st</sup> till 21 <sup>th</sup> day) + Infected bacterial strain (pervious dose)
Group (D)	16	Infected bacterial strain (pervious dose) + After 8 day post infection (Amoxicillin antibiotic) 10 mg/kg.B.Wt for 8day
Groups (E)	16	10% Neem leaves extract in water at (1 <sup>st</sup> till 21 <sup>th</sup> day) + Infected bacterial strain (pervious dose) + After 8 day post infection (Amoxicillin antibiotic) 10 mg/kg.B.Wt for 8day

# Table 2: Experimental design of different groups

#### Preparation of *Neem* leaves extracts (NLE)

*Neem* leaves were shade dried and powdered, the aqueous extract was prepared from powdered *Neem* leaves. One hundred gram *Neem* leaves powder was boiled in 1 L water / 15 min, then after straining the extract added to drinking water to make the volume of 1L (**Raheja,2004**).

## 2.6. Histopathological examination.

Tissues specimens from liver, heart, air sac, lung, kidney, duodenum, cecum, bursa of fabricius, spleen and pancreas which were fixed with 10% buffered formalin with dehydrated in alcohols, embedded in paraffin, cleared in xylene, and sectioned at 5 µm, the sections were stained with H&E which examined for any pathological changes according (Suvarna al.,2018),the to et histopathological lesion grading was calculated by description of histomorphological changes in 5 fields per section for each examined organ according to (Katherinen et al., 2013).

#### 2.7. Hematological investigation.

At the end of treatment, two blood samples were taken from wing vein of 5 birds of each group:

First blood samples was collected in EDTA tubes for estimation of total erythrocyte count ,hemoglobin concentration (Hb), packed cell volume (PCV), mean corpuscular volume (MCV), MCH ,MCHC and total differential leukocyte count (TLC), according to (Schalm *et al.*, 1975).

Second blood samples was collected without anticoagulant in clean dry centrifuge tube to obtain

clear serum for estimation of alanine amino transferase (ALT) and aspartate amino transferase (AST) (Reitman and Frankel, 1975), creatinine (Slot, 1965) uric acid (Sanders and Pasman, 1980), catalase activity (Sinha, 1972), IL6 (Unvera and Mcallister, 2018) and IgA and IgM (Giambrone and Ronald, 1986).

#### 2.8. Statistical analysis.

The pervious data were analyzed statistically using SPSS program version (23), the standard deviation and averages of different groups were calculated, using ANOVA test for comparison between the different groups and followed by post hoc test using Duncan multiple range (DMR) test for comparisons between means of groups. The means with same letter in each column are not significant, while different letter from each other significant at the 5-percent probability level (p value at 0.05), as described by (Tamhan and Dunlop,2000).

#### 3. Results

## 3.1. Bacteriological and serotyping finding.

In the present study, out of 200 samples, one hundred four isolates were positive for *E.coli* (52%). Serotyping of *E.coli* isolates revealed their distribution in eight serotypes, high incidence ratio was O<sub>6</sub> (23%), followed by O<sub>119</sub>, O<sub>2</sub>, O<sub>149</sub> (15.4%) for each, whereas O<sub>124</sub>, O<sub>91</sub>, O<sub>128</sub>, O<sub>55</sub> had the lowest incidence in *E.coli* strains (7.7%), (**Table 3**).

Serotype	No. of isolates(%)
06	24/104(23%)
0119	16 /104(15.4%)
02	16 /104(15.4%)
O146	16 /104(15.4%)
0124	16 /104(7.7%)
091	8 /104(7.7%)
0128	8 /104(7.7%)
055	8 /104(7.7%)

Table 3: Serotypes distribution of Escherichia coli isolates between broiler chickens:

#### 3.2. Studying the phenotypic antimicrobial resistance profiles of isolates.

The highest antimicrobial resistance levels were found against amoxicillin (100%), followed by

apramycin, ampicillin and tetracycline (84.6%) for each, then streptomycin and erythromycin in percentage of (76.9%), while the lowest resistance was against doxycycline (53.8%), (Table 4).

#### 3.3. Confirmation of Isolates by PCR, figure (1). 3.3.1. Investigation of genotypic virulence attributes of isolates by PCR.

Ten E.coli isolates with multidrug resistance phenotypic attributes were randomly selected and tested by PCR, (Table 5), the results revealed that all 10/10(100%) of the tested E.coli isolates were positive for each (phoA and iss) genes as demonstrated in (Figs.1A and1C), while the acquisition for (iroN and ompT) virulence genes were detected with percentage (80% for each) (Figs.1B and 1D).

Chemotherapeutic Group	Chemotherapeutic Agents / Disc Potency Mg/disc	No. of resistant Strains (%)
Aminoglycosi-des	Streptomycin (10µg)	80(76.9%)
	Apramycin (15 μg)	88(84.6%)
Tetracyclines	Tetracycline (30µg)	88(84.6%)
	Doxycycline (30µg)	56 (53.8%)
β-Lactams	Ampicillin (10ug)	88(84.6%)
	Amoxicillin (25 μg)	104(100%)
<b>Diaminopyri-midine</b>	Trimethoprim (10 µg)	72 (69.2%)
Quinolones	Norfloxacin (10ug)	48 (46.2%)
	Nalidexic acid (30 µg)	64 (61.5%)
Macrolides	Erythromycin (50 μg)	80(76.9%)

Table 4. Phenotynic resistance profiles.

# **3.3.2.** Investigation of genotypic resistant attributes of isolates by PCR.

β- lactamases resistant genotypic attributes was tested by PCR for the presence of (*bla*CTX-M) gene 10/10 (100%) as shown in (**Fig.1F**), aminoglycosides and quinolones resistant were tested for (*aad*AI and *qnr*S) genes, which were confirmed in 9/10 (90% for

each) of the tested E.*coli* isolates as shown in (Figs.1E and 1I), followed by macrolides and tetracycline resistance (*erm*B and *tet*A) genes which were detected in 8/10 (80% for each) of isolates as shown in (Figs.1H and 1J), while resistance genes for trimethoprime sulfamethoxazole (*sul*I) genes was revealed 7/10 (70%) as shown in (Fig 1G).

Table 5: PCR amplifications results of different virulence and resistant genes of isolates:

Isolates no.			Resistant genes								
		phoA	iroN	iss	ompT	aadAI	blaCTX- M	ermB	sulI	tetA	qnrS
1	06	+	+	+	+	+	+	+	+	+	+
2	0119	+	+	+	-	+	+	+	+	-	+
3	O6	+	+	+	+	+	+	+	+	+	+
4	0119	+	+	+	+	+	+	+	-	+	+
5	02	+	+	+	-	-	+	+	-	+	+
6	O146	+	+	+	+	+	+	+	+	+	+
7	0124	+	+	+	+	+	+	+	+	+	+
8	O91	+	-	+	+	+	+	-	+	+	+
9	0128	+	+	+	+	+	+	+	+	+	+
10	O55	+	-	+	+	+	+	-	-	-	-
Tota	al (%)	10/10 (100%)	8/10 (80%)	10/10 (100%)	8/10 (80%)	9/10 (90%	10/10 (100%)	8/10 (80%)	7/10 (70%)	8/10 (80%)	9/10 (90%)

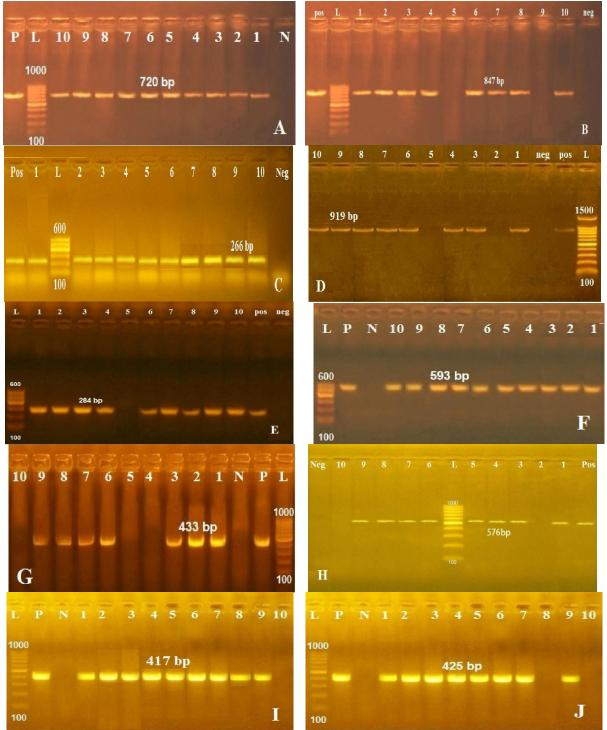

**Fig. (1):** Agarose gel electrophoresis of PCR amplified products, Lane (L): DNA molecular size marker, lane (P): positive control, lane (N): negative control, (A): lane 1-10 positive for *pho*A at 720bp, (B): lane 5,9 negative for *iroN* at 847bp, (C): lane 1-10 positive for *iss* at 266bp, (D): lane 2,5 negative for *ompT* at 919bp, (E): lane 5 negative for *aadAI* at 284bp, (F): lane 1-10 positive for *blaCTX*-M at 593bp, (G): lane 4,5,10 negative for *sull* at 433bp, (H): lane 2,10 negative for *tetA* at 576bp, (I): lane 1-9 positive for *qnrS* at 417bp, (J): lane 8,10 negative for *ermB* at 425bp.

# 3.4. Histopathological finding of experimental chicks.

#### Clinical signs and gross lesions: Clinically.

The birds infected with *E. coli* isolate  $O_{119}$  0.5 ml/10<sup>8</sup> CFU after 8 days of infection showed weakness, dropped wings, inability to move, greenish to brownish diarrhea with or without respiratory signs.

# Grossly,(Fig.2):

In infected chickens (GB), the most relevant lesions of colibacillosis were fibrinous pericarditis, fibrinous perihepatitis (Fig.2a), and airsacculitis (Fig.2b) which mean covering the heart, liver, and air sacs with thick fibrinous membrane accompanied with caseated materials. Some of these fibrinous membranes were easily separated and others adhered with the serosal surface. The air sacs were thicken, opaque, and yellowish. The internal organs as liver, heart, lung, spleen, kidney, pancreas appeared congested. Bursa appeared atrophy in most necropsied cases. The two ceci of most birds filled with greenish or brownish content with gas (Fig.2c), the mortality rate was (75%).

The *Neem* treated chicks before and after infection (GC) showed congested hepatic parenchyma and internal organs (**Fig.2d**). However, the neem-treated group before infection and antibiotic-treated after infection (GE) showed the best results of improving healthy state of chicks followed by antibiotic-treated group after infection (GD)which showed normal health condition of affected birds (**Fig.2e**).

# Liver, (Fig.3):

Control positive group (GB) showed fibrinous membrane in the hepatic peritoneal cavity which composed from dilated capillaries, fibrin exudate, inflammatory cells and caseated materials. Moreover, congested hepatic vasculatures with presence of fibrinous thrombi within some vessels were also detected .Degenerative and necrotic changes were seen in large number of hepatocytes. The most frequently inflammatory cells infiltrations as heterophils, lymphocytes, macrophages, and plasma cells were seen in the hepatic peritoneal sac, (Fig.3a). While, group (C) showed mild degenerative changes within certain hepatocytes (Fig.3b). Group (D) showed dilated some blood vessels and sinusoids (Fig.3c). While group (E) showed apparently normal hepatic acini and hepatic vasculatures. However, dilated some hepatic sinusoids were also detected, (Fig.3d).

# Heart, (Fig.4):

Control positive group (GB) showed fibrinous pericarditis which represented by adhesions between the pericardium and epicardium by fibrin threads, inflammatory cells infiltration and caseated debris. Interstitial myocarditis were also detected which consisted of inflammatory cells infiltration between degenerated myocardial fibers (Fig.4a). While group (C) showed mild thickening of the pericardium by few amount of fibrin and caseated debris beside presence of interstitially inflammatory cells infiltrtions (Fig.4b). Group (D) showed mild interstitial myocarditis and degenerative changes of some cardiac muscle fibers (Fig.4c). While group (E) showed apparently normal cardiomyocytes and pericardium. But some myofibers appeared degenerated. (Fig.4d).

# Air sacs, (Fig.5) :

Control positive group (B) showed thickened membrane which represented by caseated debris intermixed with heterophils, macrophages, plasma cells and lymphocytes in addition to dilated capillaries and fibrin exudates (Fig.5a). While group (C)showed mild thickening of the membranes by dilated capillaries and serofibrinous exudate (Fig.5b).Group (D) showed reduced thickness of the inflamed membrane (Fig.5c).While group (E) showed apparently normal air sacs with mildly dilated capillaries (Fig.5d).

# Lung, (Fig.6):

Control positive group (B) showed congestion in pulmonary blood vessels, infiltrations of heterophils, macrophages and lymphocytes in peribronchial alveoli and wall of bronchus. Fibrinous and caseated exudate was seen within some bronchi and parabronchial lumina (6.a). While group (C) showed serofibrinous exudate within parabronchial lumina as well as mild congested pulmonary blood vessels (Fig.6b). Group (D) showed mild dilated blood vessels beside inflammatory cells infiltration within some air vesicles (Fig.6c). While group (E) showed apparently normal cytoarchitectures of pulmonary tissue with presence aggregations of inflammatory cells in some areas, (Fig.6d).

# Kidney, (Fig.7) :

Control positive group (B) showed congestion of renal blood vessels and necrosis of some renal tubules. (Fig7a).While group (C) showed dilated some renal blood vessels with degenerative changes of some renal tubular epithelium (Fig7b), also Group (D) have degenerative changes in some renal tubular epithelium. (Fig7c).While group (E) showed apparently normal glomerular and tubular structures, (Fig.7d).

# Duodenum, (Fig.8):

Control positive group (B) showed duodenitis which represented by numerous leukocytic infiltrations within submucosa and desquamated epithelium within intestinal lumen admixed with necrotic debris (Fig.8a).While group (C) showed desquamated epithelial lining villi in addition to submucosal inflammatory cells infiltrations (Fig.8b). Group (D) showed numerous inflammatory cells infiltritions within submucosa (Fig.8c).While group (E) showed apparently normal intestinal layers with numerous goblet cells on villi. (Fig.8d).

# Cecum, (Fig.9):

Cecitis were demonstrated as dilated submucosal blood vessels, desquamated epithelium lining mucosa and leukocytic infiltrations within cecal wall in group (B), (Fig.9a). While group (C) showed heavy submucosal inflammatory cells infiltrations (Fig.9b).Group (D) showed moderately inflammatory cells infiltrations within submucosa (Fig.9c). While normal intestinal layers with few number of leukocytic infiltration in submucosa in group (E), (Fig.9d).

# Bursa of Fabricius, (Fig.10):

Control positive group (GB) showed depleted some lymphoid follicles and caseated material with leukocytic infiltrations within other follicles. (Fig.10a). While group (C) showed mild interstitial edema between follicles and caseated material in some follicles (Fig.10b). Group (D) showed apparently normal lymphoid follicles with mildly depleted some follicles (Fig.10c). While normal lymphoid populations were showed in group (E), (Fig.10d).

## Spleen, (Fig.11) :

Control positive group (B) showed lymphoid depletions with fibrinous and caseated exudate in some follicles. Moreover, thickening of covering serosal membrane by fibrin exudate, inflammatory cells infiltrations was seen (Fig.11a). While group (C) showed depletion of some white pulp lymphoid aggregations (Fig.11b).Group (D&E) showed proliferation of reticuloendothelial cells of the spleen which indicating ameliorative effect, (Fig.11c and11d).

## Pancreas, (Fig.12):

Control positive group (B) showed hyperplastic mesothelium lining serosal membrane with thickening of the membrane by fibrin threads and leukocytic infiltrations, degenerative and necrotic changes within pancreatic acini were also detected. (Fig.12a).While group (C) showed degenerative changes of some pancreatic acini beside multiple foci of inflammatory cells infiltration, (Fig.12b). Group (D) showed apoptotic some epithelial lining pancreatic acini, (Fig.12c). While group (E) showed apparently normal pancreatic tissue with presence degenerative changes of epithelial lining some acini, (Fig.12d).

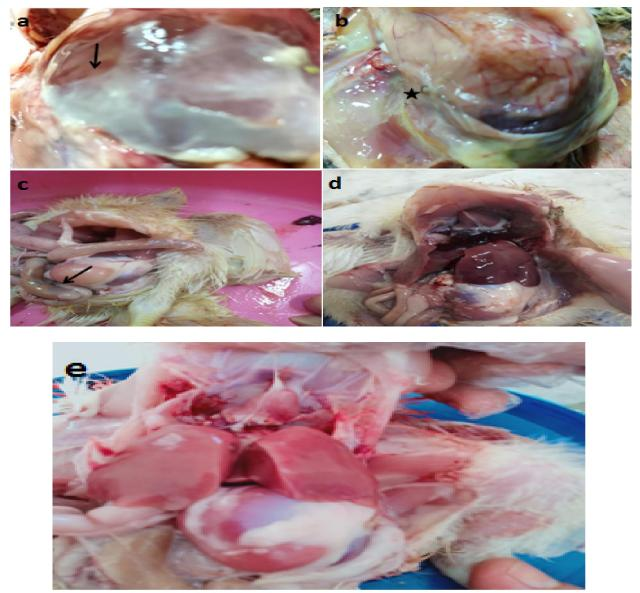

**Fig.2:** Gross picture of group (B) showed (a) Fibrinous perihepatitis (arrow), (b) Airsaculitis (star), (c) Gases filled cecum (arrow), (d) Group (C) showed congested hepatic parenchyma and internal organs, (e) Group (D,E) showed apparently normal internal organs.

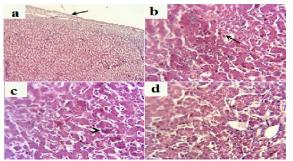

Fig. 3: photomicrograph of liver H&E X 400 showing:

(a): Group (B) showed fibrinous membrane in the hepatic peritoneal cavity (arrow) and degenerative and necrotic changes in large number of hepatocytes , (b): Group (C) showed mild degenerative changes within certain hepatocytes (arrow), (c): Group (D) showed dilated some sinusoids (arrowhead), (d): Group (E) showed apparently normal hepatic acini and dilated some hepatic sinusoids.

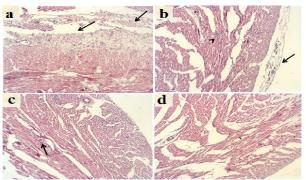

Fig.4: photomicrograph of heart H&E X 100 showing:

(a): Group (B) showed fibrinous pericarditis (arrows) and interstitial myocarditis,(b): Group (C) showed mild thickening of the pericardium by few amount of fibrin and caseated debris (arrow) beside presence of interstitially inflammatory cells infiltrations (arrowhead), (c): Group (D) showed mild interstitial myocarditis (arrow), (d): Group (E) showed apparently normal cardiomyocytes and pericardium with presence some degenerated myofibers.

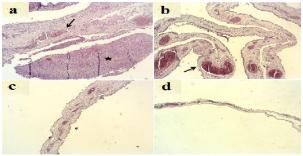

Fig .5: photomicrograph of air sac H&E X 100showing:

(a): Group (B) showed thickened membrane by caseated debris intermixed with inflammatory cells (star) in addition to dilated capillaries (arrow) and fibrin exudates,(b): Group (C) showed mild thickening of the membranes by dilated capillaries (arrow) and serofibrinous exudate, (c): Group (D) showed reduced thickness of the inflamed membrane., (d): Group (E) 16 days PI showing apparently normal air sacs with mildly dilated capillaries.

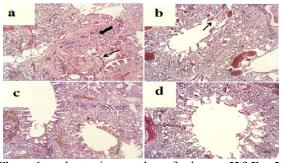

Fig .6: photomicrograph of lung H&E X 100showing:

(a): Group (B) showed inflammatory cells infiltrations in the wall of bronchus (thick arrow) beside fibrinous and caseated exudate within some bronchi and parabronchial lumina (arrow), (b): Group (C) showed serofibrinous exudate within parabronchial lumina (arrow) as well as mild congested pulmonary blood vessels, (c): Group (D) showed mild dilated blood vessels beside inflammatory cells infiltration within some air vesicles, (d): Group (E) showed apparently normal cytoarchitectures of pulmonary tissue with presence aggregations of inflammatory cells in different areas.

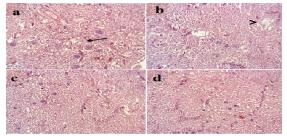

Fig .7: photomicrograph of kidney H&E X 100showing:

(a): Group (B) showed necrosis of some renal tubules (arrow), (b): Group (C) showed dilated some renal blood vessels (arrowhead) beside degenerative changes of some renal tubular epithelium, (c): Group (D) showed degenerative changes in some renal tubular epithelium, (d): Group (E) showed apparently normal glomerular and tubular structures.

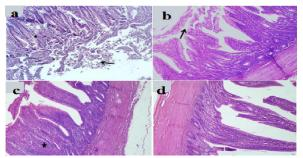

Fig .8: photomicrograph of duodenum H&E X 100showing:

(a): Group (B) showed desquamated epithelium within duodenal lumen admixed with necrotic debris (arrow) and numerous leukocytic infiltrations within submucosa, (b): Group (C) showed desquamated epithelial lining villi (arrow) in addition to submucosal inflammatory cells infiltrations, (c): Group (D) showed numerous inflammatory cells infiltrations within duodenal submucosa (star),(d): Group (E) showed apparently normal intestinal layers with numerous goblet cells on villi.

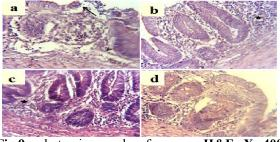

Fig.9: photomicrograph of cecum H&E X 400 showing:

(a): Group (B) showed dilated submucosal blood vessels (arrowhead), desquamated epithelium lining mucosa (arrow) and leukocytic infiltrations within cecal wall., (b): Group (C) showed heavy submucosal inflammatory cells infiltrations (star), (c): Group (D) showed mild inflammatory cells infiltrations within cecal submucosa (star),(d): Group (E) showed apparently normal intestinal layers with few number of leukocytic infiltration in submucosa.

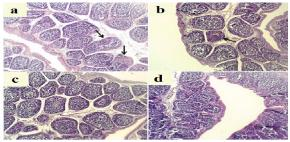

Fig .10: photomicrograph of Bursa of Fabricius H&E X 100showing:

(a): Group (B) showed depleted some lymphoid follicles with caseated material (arrows), (b): Group (C) showed mild interstitial edema between follicles and caseated material in some follicles (arrow)., (c): Group (D) showed apparently normal lymphoid follicles with mildly depleted some follicles, (d): Group (E) 16 days PI showing apparently normal lymphoid populations.

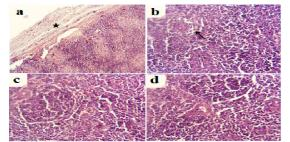

Fig. 11: photomicrograph of spleen H&E X 400 showing:

(a): Group (B) showed lymphoid depletions in some follicles and thickening of covering serosal membrane (star), (b): Group (C) showed mild interstitial edema between follicles and caseated material in some follicles (arrow),(c): Group (D) showed apparently normal white pulp lymphoid populations., (d): Group(E) showed apparently normal white pulp and proliferation of reticuloendothelial cells.

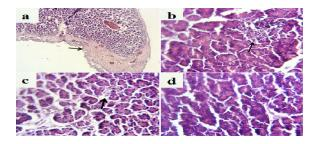

**Fig.12**: photomicrograph of pancreas **H&E X 400** showing:

(a): Group (B) showed thickening of the pancreatic serosal membrane by fibrin threads and leukocytic infiltrations (arrow).,(b): Group (C) showed degenerative changes of pancreatic acini beside foci of inflammatory cells infiltration (arrow)., (c): Group (D) showed apoptotic some epithelial lining pancreatic acini (arrow),(d): group (E) showed apparently normal pancreatic tissue with degenerative changes of some epithelial lining acini.

## 3.5. Hematological results.

There was a significant decrease in RBCs count, Hb concentration and PCV% in GB,GC and GD, as compared with control group GA the most significant decrease in infected group GB. MCV was increased in group B, C and D compared with control group. MCH and MCHC were not significantly changed in all groups compared with control group, all examined parameters in group E not significantly changed compared with the control group, **Table (7)**.

LeuKogram **Table (8)**, there was a significant increase in TLC ,heterophils and monocytes in groups B, C and D as compared with control group A, whereas lymphocytes was decreased significantly in groups B,C and D. Eosinophil and basophils were not significantly changed compared with control group.

Total and differential leukocytic values were not significantly changed in group E compared with control group.

#### 3.6. Biochemical Results.

A significant increase in ALT ,AST enzymes ,uric acid ,creatinine , IgA , IgM and IL6 in groups B ,C and D compared with the control group A, the highest increase was in group B, while a significant decrease in catalase enzyme in groups B, C and D compared with control group A.

All examined biochemical parameters in group E were not significantly changed compared with control group, **Table (9)**.

Organ	Lesions	(GA)	(GB)	(GC)	(GD)	(GE)
	Fibrinous perihepatitis	-	+++	-	_	_
-	Degenerative and necrotic changes	-	++	++	+	-
Liver	Inflammatory cell infiltrations	-	++	+	-	+
-	Congested hepatic blood vessels	-	++	+	+	-
-	Thrombi within hepatic vasculatures	-	+++	+	- + + + + + + + + + + + + + + + + + + +	-
	Fibrinous pericarditis	-	+++	++	+	-
-	Interstitial myocarditis	-	++	+	+	-
Heart -	Degenerated cardiomyocytes	-	++	+	+	+
-	Congested blood vessels	-	+++	-	-	-
	Caseated materials	-	+++	-	-	-
	Fibrinous exudate	-	+++	+	+	-
Air sac –	Dilated capillaries	-	++	++	+	-
-	Inflammatory cells	-	+++	+	+	+
	Bronchial exudate	-	++	+	-	-
Lung	Inflammatory cells infiltrations	-	+++	+	+	-
<u> </u>	Congested pulmonary blood vessels	-	+++	++	- + + + + + + + + + + + + + + + + + + +	+
V' day and	Degenerated and necrotic changes	-	++	+	+	-
Kidney –	Congested renal blood vessels	-	++	++	+	-
D	Desquamated villus epithelium	-	+++	++	+	-
Duodenum -	Leukocytic infiltrations	-	+++	+	- + + + + + + + + + + + + + + + + + + +	-
	Desquamated mucosal epithelium	-	+++	+	+	-
Cecum	Leukocytic infiltrations	-	++	++	+	+
-	Dilated submucosal blood vessels	-	+++	+	+	-
Darrente	Lymphoid depletions	-	++	-	-	-
Bursa –	Caseated materials within follicles	-	++	-	+	-
	Thickening seosal membrane	-	++	+	+	-
Spleen	Lymphoid depletion	-	++	+	-	-
	Fibrinous thrombi within vasculatures	-	+++	++	- + + + + + + + + + + + + + + + + + + +	-
	Fibrinous exudate on capsule	-	+++	+	+	-
Pancreas	Foci of inflammatory cells infiltrtion	-	++	++	- + + + + + + + + + + + + + + + + + + +	-
-	Degenertive changes of acini	-	++	+		-

# Table 6: Summarized the lesion scores of many histopathological lesions within different organs among different groups:

(GA): Control –ve, (GB): Control +ve, (GC): neem–treated group, (GD): antibiotic-treated group after infection, (GE): neem-treated group, (-) No alterations, (+) Mild, (++) Moderate, (+++) Severe alterations.

Table 7: Hematological result	ts hetween differen	t experimental groups	: (Mean+SD) N=5
Table 7. Hematological result	is between uniteren	it experimental groups	(mican±ob) it o

Groups	RBCs	Hb	PCV	MCV	MCH	MCHC
-	10 <sup>6</sup> /cm	gm/dl	%	fl	pg	gm/dl
GA	3.44 a ±	$10.42 a \pm$	36.38 a ±	$105.67 c \pm$	$30.29\pm4.78$	$28.64 \pm 3.70$
	0.67	0.07	0.40	8.72		
G B	2.32 d ±	$8.10 d \pm$	$28.66 d \pm$	123.53 a	$34.91 \pm 5.09$	$28.26 \pm 5.11$
	0.58	0.05	0.39	$\pm 11.81$		
GC	2.75 c ±	8.74c ±	30.94 c ±	112.51 b ±	$31.78 \pm 5.12$	$28.25 \pm 2.78$
	0.55	0.09	1.09	10.56		
G D	3.12 b ±	$9.48 b \pm$	$33.60 b \pm$	$107.69 c \pm$	$30.38 \pm 6.15$	$28.21 \pm 4.06$
	0.51	0.11	0.37	9.87		
G E	3.48 a ±	10.46 a ±	35.67 a ±	102.76 c ±	$30.06 \pm 5.90$	$29.25 \pm 6.11$
	0.77	0.12	0.55	10.00		
Pr>f	0.012	0.025	0.042	0.247	0.218	0.180
Significance	Yes	Yes	Yes	No	No	No

Groups	TLC	Lymphocytes	Heterophils	Monocytes	Eosinophils	Basophils
	10 <sup>3</sup> /cm					
GA	$14.52 d \pm$	$7.36 a \pm 0.11$	$4.54 d \pm 0.25$	$1.84 \text{ d} \pm 0.25$	$0.43\pm0.01$	$0.35\pm0.02$
	0.24					
G B	28.92 a ±	$4.64 d \pm 0.12$	16.47 a ±	$7.04 a \pm 0.16$	$0.43 \pm 0.01$	$0.34\pm0.02$
	0.35		0.16			
GC	24.14 b ±	$5.32 c \pm 0.07$	12.13 b ±	$5.96 b \pm 0.12$	$0.45 \pm 0.01$	$0.31 \pm 0.02$
	0.49		0.29			
G D	19.28 c ±	$6.78 b \pm 0.04$	$8.04 c \pm 0.34$	$3.74 c \pm 0.10$	$0.41 \pm 0.02$	$0.31 \pm 0.03$
	0.46					
DE	$14.62 d \pm$	7.76 a ± 0.25	$4.30 d \pm 0.10$	$1.82 d \pm 0.23$	0.41 b ±	$0.32\pm0.01$
	0.23				0.02	
Pr>f	0.760	0.383	0.740	0.072	0.002	0.011
Significance	No	No	No	No	Yes	Yes

Table 8: Lukogram of different experimental groups. (Mean ± SD) N=5

Table 9: Some biochemical parameters of different experimental groups. (Mean ± SD) N=5

Groups	ALT	AST	U.acid	Creat	Catalase	IgA	IgM	IL6
	U/L	U/L	mg/dl	mg/dl	ng/ml	ng/ml	ng/ml	Pg/ml
G A	10.64 b	165.96 c ±	2.33 c ±	$0.43d\pm0.07$	0.62 a ±	$0.44 \ a \pm$	$2.32 c \pm$	1.42d±0.
	$\pm 0.48$	1.87	0.03		0.03	0.53	0.03	05
G B	31.21 a	297.74 a $\pm$	4.43 a ±	0.87a ±0.01	$0.24 d \pm$	$0.77 c \pm$	4.43 a ±	5.14 a
	$\pm 1.77$	14.26	0.15		0.07	0.01	0.15	±0.12
GC	18.89	216.51 b ±	3.15 b	$0.48c \pm 0.08$	$0.36c \pm$	$0.58 b \pm$	$3.16 b \pm$	1.97c
	c± 1.42	10.74	±0.29		0.09	0.01	0.29	$\pm 0.10$
G D	14.68 b	$189.33 c \pm$	$3.20 b \pm$	$0.59 b \pm .01$	$0.44 b \pm$	$0.56 b \pm$	$3.20 b \pm$	3.90 b
	$\pm 0.94$	3.38	0.17		0.08	0.01	0.17	$\pm 0.11$
G E	12.54 b	$170.68 c \pm$	$2.7b c \pm$	$0.46 d \pm 0.05$	$0.60a \pm$	$0.46 a \pm$	$2.77 \text{ bc} \pm$	1.51d
	$\pm 0.54$	0.92	0.07		0.03	0.01	0.07	$\pm 0.02$
<b>Pr &gt; f</b>	0.006	0.000	0.000	0.001	0.000	0.461	0.000	0.000
Significan	Yes	Yes	Yes	Yes	Yes	No	Yes	yes
ce								

# 4. Discussion

The emergence of multidrug antibiotic-resistant bacteria (MDR) has been as a result of common and frequent use of antibiotics in veterinary medicine as well as in industry and agriculture. In this investigation, high recovered rate of *E.coli* isolates (52%) was recorded, similar results were reported by (Soad *et al.*,2017) who isolated in percentage of 60%. Serotyping of isolates confirmed the identification of O<sub>6</sub> (23%) and O<sub>2</sub>, O<sub>119</sub>, O<sub>149</sub> (15.4%) which were the most common serotypes, these result were agreement with that recorded by (Hedican *et al.*, 2009).

One health approach unanimously confirm the importance relation between humans, animals and the environment which following WHO guidelines to use medically important antimicrobials in food producing animals was help on limiting the problem of antimicrobial-resistant and food safety concerns and how to manage (WHO,2017). Several recent studies have documented antibiotic resistance especially among APEC strains (Khan *et al.*,2002). These studies were in matching with our study which recorded high levels of resistance against some antimicrobial agents including: Amoxicillin (100%), followed by apramycin, ampicillin and tetracycline (84.6%) for each, then streptomycin and erythromycin (76.9%), these results were agreement with (Abd El Tawab *et al.*,2015).

PCR depend on genetic determinants rather than the phenotypic traits as the culture does, which allowing the identification of different species instead if gone not detected by using only the classical phenotypic dependent culture assay (Alnahass *et al.*,2016). Furthermore, highly specific, it is simple, can provide results on the same day of sample for evaluation, which is a potential advantage in epidemiological studies and outbreaks (Shanta *et*  *al.*,2001). Consequently, studying the distribution of virulence genes could contribute in clarifying the pathogenesis of diseases in broiler chickens.

In our study, a general *E.coli* (*phoA*) gene was detected in all isolates (100%) which confirmed presence of *E. coli* species, the results agree with **(Hu** *et al.*,**2011)** who detected (95%) of *E. coli* isolates had (*phoA*) gene.

With regard to the prevalence of virulence genes among *E. coli* isolates, it was recorded that (100%) of *E. coli* isolates have (*iss* gene), this result is consistent with a previous report by (Ewers *et al.*, **2007**) who detected (*iss* gene) in APEC with higher percentages (95.5%) which have important role in *E. coli* pathogenicity with a potential target for developing novel therapeutics and prevention strategies.

Studying the genotypic virulence attributes of *(iroN gene)* which associated with *E. coli* virulence especially in bacteria causing septicemia which use these system to get the heme molecule to survive in the host and aquatic habitat, the results revealed the detection of *(iroN gene)* in 8/10 (80%) of the tested multidrug resistance *E. coli* isolates, similar result was recorded by **(Master et al.,2011)** who detected in (90%) of tested isolates.

The recorded results revealed also that 8/10(80%) of *E. coli* isolates were positive for *(ompT* gene) that is responsible for the production of outer membrane protease of bacteria and attachment to the host, this result is consistent with **(Jeong et al.,2012)** who documented the prevalent carriage of *(ompT* gene) in APEC strain with percentages (94.1%).

According to phenotypic attributes of isolates, PCR was applied for studying the antimicrobial genotypic characters through the detection of  $\beta$ -Lactams resistance gene (*bla*CTX-M), all ten MDR *E.coli* isolates were positive 10/10 (100%), the result agree with (**Bass et al.,1999**) who detected (100%) of isolates carried this gene.

Moreover, aminoglycosides and quinolones resistance genes among ten MDR *E. coli* isolates were revealed the high prevalence 9/10 (90%) of (aadAI and qnrS) genes of tested isolates, in another study (aadAI gene) was present in several avian *E.* coli isolates(**Bass** et al.,1999) in USA, while in Egypt lower prevalence rate was noted (64%) for (qnrS gene) (Ammar et al.,2015).

With regarded to the distribution of macrolides and tetracycline resistance genes (*ermB* and *tetA*), the results revealed that 8/10 (80% for each) of *E.coli* isolates, which is higher than the previous studies performed in Egypt (45% for each) ((Ammar et *al.*,2015), moreover, in our study trimethoprime sulfamethoxazole resistance gene (*sul*I) was detected in (70%) of ten MDR *E. coli* isolates, the results nearly agreed with (Eid and Erfan ,2013) who detected (100%) of isolates carried these genes.

For decades, the antibiotic growth promoters has been used to improve poultry performance, while recently the European Union (EU) bans these products and concerns great interest in natural alternatives to over the microbial resistance (Alcicek *et al.*,2004),so the current study directed to control colibacillosis by use of herbal medicines. *Neem* (Azadirachta indica) which is one of the most useful traditional medicine.

E.coli cause colisepticemia, coligranuloma (Hjarre's disease), avian cellulites (inflammatory process), air sacculitis, salpingitis, swollen head syndrome, pericarditis, enteritis, peritonitis and panophthalmitis (Barens and Gross, 1997). In the present study, high mortality rate in infected group (B) (75%) with severe depletion of lymphocytes in spleen and bursa of fabricius, also in some cases, congestion of bursa fabricius and sero-fibrinous exudation in capsule were be observed, moreover, gross lesions of lymphoid organs in group (B) revealed that congestion, enlargement of spleen, atrophied of bursa fabricius, liver and kidney showed congestion and swollen, while in groups (D,E) showed mild congestion, similar signs were recorded by (Tonu et al., 2011).

The histopathological lesions of lymphoid organs in group (B) showed that spleen serofibrinous exudation along with leukocytic cells with infiltration in capsule and depletion of lymphocytes, coagulative necrosis with reticulo endothelial cell hyperplasia, fibrinous exudates are due to acute inflammatory reaction caused by beta hemolycin toxin secreted by *E.coli* which lead to increasing in vascular permeability, this strong injury lead to fibrinogen escaping to the surrounding tissue **(Vagad, 1995)**.

In addition to the previous, bursa of fabricius exhibited severe lymphocytic depletion leading to formation of cystic structure, liver showed degeneration of hepatocytes with vacular degeneration, this pathological changes attributed to detoxification and excretion of endotoxins and enterotoxin appear by E.coli, kidney showed tubular degeneration, granular eosinophilic cvtoplasm necrosis of tubular epithelial cells, and area of hemorrhage in the kidney of broiler chicks, these pathological findings resulted from E.coli toxins, lungs suffered from severe congestion, infiltration of heterophils, macrophages and lymphocytes in bronchus wall as in the peribronchial alveoli, duodenum revealed severe infiltration of leukocytes mainly lymphocytes, heterophils and macrophages in the submucosa of duodenal wall with enlarged these pathological findings mucosal glands,

attributed to detoxification and excretion of enterotoxin and endotoxins with inflammatory reaction, the results agreed with (**Dutta** *et al.*, 2012).

The infected group which treated with Neem (NLE) and infected group which treated with amoxicillin (D.E), were significant groups improvement in histopathological lesions. Follicles were observed with reticuloendothelial cells, hyperplasia in spleen and bursa indicating recovery. Clear mild vaculation of sinusoidal spaces, focal areas of infiltrated inflammatory cells and hepatocytes, also mild swollen tubular epithelial cells were observed, these result agreed with (Kumari and Gupta,2014). Microscopically, all sacrificed birds in group (D,E) did not reveal homogenous severity of lesions in all organs as study recorded by (Ghosh et al., 2006).

On otherwise, the haematological parameters in experimentally E.coli infected chicks supplemented with Neem leaf extract group (C), revealed a significant decrease in RBCs counts , Hb concentration and PCV% with a significant increase in MCV in chicken in group B lead to macrocytic normochromic anemia due to non-significant change in MCH and MCHC, these anemia may be due to diarrhea or breakdown of erythrocyte by the hemolytic enzymes which produced by E.coli, these results agree with (Justice et al.2006 and Hayder and Shayma,2011). Groups (C and D) showed improvement in the hemogram. Also chicks in group (E) were improved more than other group may be due to antioxidant effect of Neem and bactericidal effect of amoxicillin on E.coli our results agree with (Sharma et al., 2016).

Concerning the Leukogram, there were a significant leukocytosis, heterophilia and monocytosis in group (B) whereas lymphocyte were significant decrease, these results in the infected group may be due to infection by E.coli and inflammation, where heterophils is the first line of defense that lead to leukocytosis, heterophilia and monocytosis which are responsible for phagocytosis of infected microorganism and damaged cells. Alteration of lukogram due to inflammatory reactions caused by infection (Doxy,1983), moreover, lukocytosis is characteristic feature of bacterial infection, our result agree with (Benjamin,2013). Groups (C and D) showed improvement of the leukogram when compared with the infected non treated group these results agree with (Haq et al. .2015).

Concerning liver enzymes in chicken in group (B) showed a significant increase in serum ALT, AST, these may be due to hepatic damage and release of enzyme from damaged cells into serum, (Amine *et al.*,2020) the hepatic damage was confirmed in our histopathological study where liver showed degenerative and necrotic changes in large number of hepatocytes, our result agree with (Maran *et al.*,2020) the treatment with amoxicillin with prophylaxis with *Neem* amole rate the liver enzyme toward normal due to high efficiency of amoxicillin in treating infection by *E,coli* with protective effect of neem due to its anti-inflammatory and antioxidant effect . These results agree with (Patil *et al*,2018).

Regarding to kidney function test, the uric acid and creatinine were increase in infected group (B), these results may be due to the effect of *E*.*coli* on kidney lead to degeneration and necrosis of renal tubules which seen histopathologically that prevent their execration leading to increase their levels in serum of infected birds (**Kwawukume** *et al.*,2013), treatment by amoxicillin of infected chicks and prophylaxis by *Neem* improve kidney function by increasing level of creatinine and uric acid toward normal level especially in group (E) which seen histopathologically, our results agree with (Amine *et al.*,2020).

The formation of free radicals or reactive species in cells were suppressed or prevented by the antioxidant. This is very fast in neutralizing any molecules with potential of developing into a free radical. Catalase consider the first line of defense antioxidant, in this study, the infected chicks by E.coli showed significant decrease in catalase enzyme this may be due to the oxidative stress produced by *E.coli* infection which lead to increase the use the antioxidant and also on decrease catalase enzyme, these results agree with (Mehta et al., et al.2009) who found a significant decrease in CAT and SOD in birds infected by E.coli, also our study revealed non-significant change in CAT enzyme in group (E) compared with control group (A) (Ighodaro,2018).

Chicken infected with *E.coli* (group B)showed a significant increase in immunoglobulin's IgA, IgM when compared with (group A), this is due to the infection with *E.coli* stimulate immune system lead to release of immunoglobulin's as mentioned by (Kabir *et al*, 2004), these results were tolerated in group (E) may be due to the immune effect of *Neem* and amoxicillin on *E.coli*, these results agree with (Jawad *et al.*,2013 and Sharma *et al.*,2016) who recorded increase production of antibodies against infectious disease by adding *Neem* leaves extract to feed of broiler and enhanced the humeral as well as cellular immune responses attributed to its immune modulatory property.

The results of IL6 showed significant increase in infected groups (B and D) as compared to control group (A), this may be due to inflammation with gram –ve bacteria *E.coli*, same data was recorded by (Jae-Won Lee *et al.*,2017) who stated that gramnegative bacterial sepsis induces high levels of IL-6 in the serum, and IL-6 expression has been suggested as a diagnostic marker of disease state , but IL6 in groups (C and E) who treated by *Neem* leaves extract showed non significant increase toward normal level, this results agree with (**Riska and Darmadi**, 2020),these were due to the inhibition of proinflammatory molecules which attributed to the antiinflammatory effect of *Neem* (**Patil et al.**,2018).

# 5. Conclusion

From this study we concluded that *Neem* leaves extract in water improve the hematological, biochemical and pathological changes that occurred due to experimentally *E.coli* infection in broiler chicken this improvement due to anti-bacterial ,antiinflammatory and immunomodulator effect of *Neem*.

## **Data Availability**

Samples were submitted to the Reference Laboratory for Veterinary Quality Control on Poultry Production for bacterial diseases, sensitivity test for specific antibiotics and PCR confirmation, Animal Health Research Institute, Zagazig laboratory' for hematological and histopathological examination.

#### **Conflicts of Interest**

%e authors declare that they have no conflicts of interest.

### Reference

- [1]. Abd El Tawab, A.A.; Ammar, A.M.; Nasef, S.A. and Reda, R.M.2015. Prevalence of *E.coli* in diseased chickens with its antibiogram pattern., *Benha Vetrinary Medical. J.*, vol.28, no.2,pp.224-230.
- [2]. Ahmad A.M. and Shimamoto, T.2014.Isolation and molecular characterization of *Echerichia coli* O157:H7 from meat and dairy products in Egypt, *Int. J. Food Microbial*,vol. 3, no. 58, pp.169-168.
- [3]. Alcicek, A. H. M. E. T; Bozkurt, M. and Çabuk, M.2004. The effect of a mixture of herbal essential oils, an organic acid or a probiotic on broiler performance. S. Afr., J. Anim. Sci. 34(4): 217-222.
- [4]. Alnahass, R.; Samy, K.; Hany, E.and Madiha, S. I. 2016. Comparison between Bacteriological Isolation and Molecular Detection of *E. coli* from Chickens Suffering from Colibacillosis and/or Diarrhea", *Alexandria Journal of Veterinary Sciences.*, vol.49, no.2,pp. 141-148.

- [5]. Amine, K. T.; Bouzid, R.; Rahem, S.; Labied, I. and Boulebda, N. 2020. Evaluation of Adverse Effects of Antibiotics on Broiler Chickens.
- [6]. Ammer, A.M.; Abd El-hamid; Eid, M. I. and El-Oksh, S. E.A. A. S.2015. Insights into antimicrobial resistance and virulence genes of emergent multidrug resistant avian pathogenic *Escherichia coli* in Egypt: How closely related are they?", *Revue Méd. Vét.*, 166, 9-10, 304-314.
- [7]. Archambault, M.; Petrov, P.; Hendriksen, R.S.; Asseva, G.; Bangtrakulnonth, A.; Hasman, H.and Aarestrup, F.M.2006. Molecular characterization and occurrence of extended-spectrum beta-lactamase resistance genes among Salmonella enterica serovar Corvallis from Thailand, Bulgaria, and Denmark", *Microb Drug Resist.*,vol. 12, no.3, pp.192-8.
- [8]. Barnes, H.J. and Gross, W.B. 1997. Colibacillosis. In: Calnek, B.W., editor. Disease of Poultry. 10th ed. University Press, Ames, Iowa State", vol. 5, pp131-141.
- [9]. Barnes, H.J. Nolan, L.K. and Vaillancourt, J. 2008.Colibacillosis. In: Diseases of poultry, the 12<sup>th</sup> edition, Saif, Y.M., chapter 18 ,pp. 691-737.
- [10]. Bass, L.; Liebert, C.A.; Lee, M.D.; Summers, A.O.; White, D.G.; Thayer, S.G. and Maurer, J.J.1999. Incidence and characterization of integrons, genetic elements mediating multiple-drug resistance, in avian *E.* coli., *Antimicrob. Agents Chemother.*, 43, 2925-2929.
- [11]. Benjamin, M.M. 2013. Outline of Veterinary Clinical Pathology. (3rdedn.)," The Iowa State University Press Ames. Iowa, USA.
- [12]. CLSI,2017.Performance Standards for Antimicrobial Susceptibility Testing; Twenty First Informational Supplement, M100S21, standard by Clinical and Laboratory Standards Institute.
- [13]. Diarra, M. S. and Malouin, F.2014. Antibiotics in Canadian poultry productions and anticipated alternatives", *Frontiers in Microbiology*, 5, 282.
- [14]. Doxy, DL.1983. Veterinary clinical pathology 19 th Ed ,London",pp. 56-60.
- [15]. Dutta, P.; Borah, M.K.; Sarmah, R. and Gangil, R.2012. Isolation, histopathology and antibiogram of *Escherichia coli* from pigeons (Columba livia).,Vet World, vol.6, no.2, pp.91-94. doi: 10.5455/vetworld.2013.91-94.

- [16]. Eid, S.E.A. and Erfan, A.M.2013. Characterization of *E. coli* associated with high mortality of poultry flocks:, *Assiut Vet. Med. J.*, 59, 51-61.
- [17]. Ewers, C.; Janssen, T.; Kiessling, S.; Philipp, H. C. and Wieler, L. H. 2007. Rapid detection of virulence-associated genes in avian pathogenic *E. coli* by multiplex polymerase chain reaction., Avian Dis., 49 (2): 269-273.
- [18]. Ewing, W.H.1986. Edwards and Ewing's Identification of Enterobacteriaceae. 4th ed. Elsevier, New York.
- [19]. Ghosh, R.C.; Hirpurkar, S.D. and suryawnshi , P.R.2006. Concurrent colibacillosis and infectious bursal disease in broiler chicks., Indian Veterinary Journal, vol. 83,pp. 1019-1020.
- [20]. Giambrone , J. and Ronald, P.1986. Vaccination of one day old broiler chicks against Newcastle disease and infectious disease during com-mercial life", *Avian Dis.*, vol. 30, no. 3, pp. 557-562.
- [21]. Haq, K.U.; Khan, A.A.; Ullah, S.and Nabi, G. 2015. Comparative efficacy of norfloxacin, clarithromycin and cefpodoxime against experimentally induced colibacillosis in pigeons. *American- Eurasian J. Toxico. Sci.*, vol. 7, no.2, pp.72-82
- [22]. Hayder A.Z. and Shayma, Z.F.2011. The effect of experimental *Escherichia coli* infection on some blood parameters and histological changes in male rats", *Iraqi J. Vet. Med.* Vol. 35, no.2, pp.22- 27,2011.
- [23]. Hedican, E.B.; Medus, C.; Besser, J.M.; Juni, B.A.; Koziol, B.; Taylor, C. and Smith, K.E.2009. Characteristics of O157 versus nonO157 Shiga toxin-producing *Escherichia coli* infections in Minnesota, 2000–2006.,*Clin. Infect. Dis.*, vol.49,pp.358–364.
- [24]. Hu, Q.; Tu, J.; Han, X.; Zhu, Y.; Ding, C.and Yu, S. 2011. Development of multiplex PCR assay for rapid detection of *Riemerella* anatipestifer, *Escherichia coli*, and *Salmonella enterica* simultaneously from ducks., *Journal of Microbiological Methods*,vol. 87, pp.64–69.
- [25]. Ibekwe, A.M.; Murinda, S.E. and Graves, A.K.2011Genetic Diversity and Antimicrobial Resistance of Escherichia coli from Human and Animal Sources Uncovers Multiple Resistances from Human Sources., *PLoS ONE.*,*vol.* 6,no.6, e20819.

- [26]. Ibrahim, E. M.2012. Pathological studies on colibacillosis in chicken Egypt., J. Agric. Res., vol.90,no.1, pp.27-39.
- [27]. Ighodaro, O.M.A.2018. First line defence antioxidants-superoxide dismutase (SOD), catalase(CAT) and glutathione peroxidase (GPX): Their fundamental role in the entire antioxidant defence grid., *Alexandria Journal* of Medicine, vol. 54, pp.287–293.
- [28]. Jae-Won Lee, H. W.; So-Yeon, P.; P.Hyun, A.; Ok-Kyoung, K.; Y.Heung, J.; Krishna, K.; Shrestha, M. P.; Jung, H. K.; Sangwoo, L.and Sei-Ryang, O. 2017. Protective effects of neem (Azadirachta indica A. Juss.) leaf extract against cigarette smoke- and lipopolysaccharide-induced pulmonary inflammation;:International journal of molecular medicine", vol.10, pp. 1932-1940.
- [29]. Jawad, Z.; Younus, M.; Rehman, M.; Maqbool, A.; Munir, R.; Muhammad, K.K. and Ali I..H. 2013. Effect of neem leaves (*Azadirachta indica*) on immunity of commercial broilers against new castle disease and infectious bursal disease., *Afr. J. Agric. Res.*, vol.8, no.37, pp.4596–4603.
- [30]. Jawad, Z.; Younus, M.; Rehman, M.; Maqbool, A.; Munir, R.; Muhammad, K.; Ali Korejo, K. and Qazi,I.H. 2013. Effect of neem leaves (*Azadirachta indica*) on immunity of commercial broilers against new castle disease and infectious bursal disease", *Afr. J. Agric. Res.*, vol.8, no.37, pp.4596–4603.
- [31]. Jeonq, Y. W.; Kim, T. E.; Kim, J. H. and Kwon ,H. J.2012. Pathotyping avian pathogenic *E. coli* strains in Korea., J. Vet. Sci.,13(2):145-152.
- [32]. Justice, S.; Hunstad, D.; Seed, P. and Hultgren, S. 2006. Filamentation by *Escherichia coli* subverts innate defenses during urinary tract infection., *Proc. Natl. Acad. Sci. USA.*, vol. 103, no.52, pp.19884-9.
- [33]. K.Sinha, A.1972. Colorimetric assay of catalase", *Anal Biochem.*, vol. 47,pp.389– 39494.
- [34]. Kapri, S.M.L.; Rahman, M.M.; Rahman, M.B.and Ahmed, S.U. 2004. the dynamic of probiotic on growth performance and immune response in broiler., *Int.J.of poult. Sci.*, vol.3, no.5,pp. 361-364.
- [35]. Katherinen, G.C.; Aliciak, O.and David, K.M.2013. Principles for valid histopathologic scoring in research, *Vet. Pathol*, VOL. 50,pp. 1007-1014.

- [36]. Khan, A.; Das, S.C.; Ramamurthy, T.; Sikdar, A.; Khanam, J.; Yamasaki, S.; Takeda, Y.and Balakrish, G.N.2002. Antibiotic ressistance, virulence gene, and molecular profiles of Shiga toxin-producing *Escherichia coli* isolates from diverse sources in Calcutta, India., J. Clin. Microbiol., vol. 40,pp. 2009– 2015.
- [37]. Kumari M.and Gupta, R.P. 2014.Sequential pathological studies of experimental Escherichia coli Infection in broiler chickens., Vet. Pract., vol.15, no. 2.
- [38]. Kwawukume, A.A.; Aninga, K.G.; Awunib, J.A. ; Otsyinac, H.and B.Awumbila.2013. The effects of *Azadirachta indica* (neem) leaf extract on white blood cell count and the immune response of chickens vaccinated with Newcastle disease vaccine," *Int. J.Curr. Sci.,vol.* 7, pp. 23-31.
- [39]. Landy, N.; Ghalamkari, G.;Toghiani F.and Yazdi, F.2011. Humoral immune responses of broiler chickens fed with antibiotic and neem fruit powder (*Azadirachta indica*) as feed additive supplemented diet., *IPCBEE*.,vol. 3,pp.153–155.
- [40]. Lee, M.D. ; Nolan, K. L. and Zavala D.2008. Editorial board for the american association of avian pathologists," A Laboratory ManualfortheIsolationandIdentificationofAvia n Pathogen Louis, Blackwell Publishing, Hoboken, NJ, USA, 5th edition.
- [41]. MacFaddin, J.F. 2000. Biochemical tests for identification medical bacteria., Warery Press Inc, Baltimore, Md. 21202 USA.
- [42]. Maran, A. M.; Weintraub, M. N.and Pelini, S. L. 2020. Does stimulating ground arthropods enhance nutrient cycling in conventionally managed corn fields?, Agriculture, Ecosystems & Environment, vol.297,pp. 106934.
- [43]. Master, N.; Wiegand, A.; Ahmed W.and Katouli, M.2011. E. coli virulence genes profile of surface waters as an indicator of water quality", Water Res., 45: 6321-6333.
- [44]. Mehdi, Y.; Letourneau-Montminy, M. M.Gaucher, Y. Chorfi, G.;Suresh, Rouissi, T.S. K.; Brar, C.;Cote, A. A.; Ramirez S. and Godbout.2018. Use of antibiotics in broiler production: Global impacts and alternatives. *Animal Nutrition*, vol.4,pp. 170–178.
- [45]. Mehta, A.; Sing, S. and Ganguly, K.2009. Impairment of intestinal mucosa antioxidant defense system during salmonella typhimurim

infection., *Dig* .*DIS*. *Sci.*,vol.43 , no.3, pp.646-651.

- [46]. Nasef, S.A.; EL-Oksh, A.S. and Ibrahim, G.A.2017. Studies on enterohaemorrhagic (EHEC) non O157:H7 strains in chicken with regard to antibiotic resistance gene on plasmid., *Assiut Veterinary Medical Journal Assiut Vet. Med. J.*, vol.63 ,no. 153, pp. 157-165.
- [47]. Nayaka, H.B.S.; Umakantha, B.; Ruban, S.W.; Murthy, H.N.N.and Narayanaswamy, H.D.2013. Performance and hematological parameters of broilers fed Neem, turmeric, vitamin E and their combinations., *Emirates J. Food Agric.*,vol. 25,pp. 483–488.
- [48]. Oswald, E. H.; Schmidt, S.; Morabito, H.; Karch, O.; Marches, A.; and Csprioli .2000. Typing of intimin genes in human and animal enterohemorrhagic and enteropathogenic *Escherichia coli*: Characterization of a new intimin., Variant. Infect. Immun., 68: 64-71.
- [49]. Patil, V.B.; Khan , M.A.; Chavhan, S.G.; Gaikwad1, N.Z.; Bhonsle, A.V. and M.K. Pati.2018. Protective eff ects of neem (Azadirachta indica) leaf powder on experimentally induced colibacillosis in broiler., *Indian J. Vet. Pathol.*, vol.42, no.4,pp. 276-280.
- [50]. Raheja,S. 2004.Studies on the effect of neem (*Azadirachta indica*) leaf extract on the pathology of experimental fowl typhoid in broiler chickens., M.V.Sc thesis, Chaudhary Charan Singh Haryana Agricultural University, Hisar.
- [51]. Reitman, S. and Frankel, S. 1957. Acolorimetric method for determination of serum glutamic oxaloacetic transaminase and serum glutamic pyruvic transaminase., Am J Clin Path., vol. 25,pp.56. Slot, C.1965. Plasma creatinine determination a new specific Jaffe reaction method., *Journal of clinical and laboratory Investigation*, vol. 17,no.4, pp. 381-387.
- [52]. Riska , H. R. and Darmadi, D. 2020. Administration of neem (Azadirachta indica A. Juss) leaf extract decreases TNF- $\alpha$  and IL-6 expressions in dextran sodium sulfate-induced colitis in rats., *J Adv Vet Anim Res.*, vol.7, no.4,pp.744–749.
- [53]. Robicsek, A.; Strahilevitz, J.; Sahm, D. F.; Jacoby, G. A. and Hooper, D. C.2006. *qnr* prevalence in ceftazidime-resistant Enterobacteriaceae isolates from the United States., Antimicrob Agents Chemother, 50:2872-2874.

- [54]. Rodriguez-Siek, K.E. Giddings, C.W. Doetkott, C. T. Johnson, M. J. Fakhr, K. and L. K. Nolan.2005. Comparison of *Escherichia coli* isolates implicated in human urinary tract infection and avian colibacillosis, *Microbial*, 151,pp. 2097-2110.
- [55]. Sabarinath, A.; Tiwari, K. P.; Deallie, C.; Belot, G.; Vanpee, G.; Metthew, V.; Sharma, R. and Hariharan, H.2011. Antimicraobial resistance and phylogenetic groups of commensal *E. coli* isolates from healthy pigs in Grenada., Research .Web med central ., 2(5):55-27.
- [56]. Sanders, G.and Pasman, A.1980. Determination of serum uric acid., *Clin Chem Acta.*,vol. 101, pp. 299-303.
- [57]. Scazzocchio, F.; Cometa, M. F.; Tomassini, L.and Palmery, M. 2001. Antibacterial activity of Hydrastis canadensis extract and its major isolated alkaloids., *Planta medica*, vol.67, no. 06, 561-564.
- [58]. Schalm, O.; Jain, N.and Carrol, E.1975. Veterinary hematology. Lea and Febiger Philadelphia Doumas, BT, Walson, WA, Biggs HG. 1971. Albumin standards and the measurement of serum albumin with bromocresol green., *Chem. Acta.*, vol. 31,pp.87.
- [59]. Schlegelova, J.; Vlkova, H.; Babak, V.; Holasova, M.; Jaglic, Z.; Stosova, T. and Sauer, P.2008. Resistance to erythromycin of Staphylococcus spp. isolates from the food chain., Veterinarni Medicina, 53, (6): 307– 314.
- [60]. Schmutter, F. M.F.1995.Antibacterial activity of Hydrastis canadensis extract and its major isolated alkaloids., *Planta. Med.*, vol.67,pp. 561-563.
- [61]. Shanta, D.; Chatterjee, A.; Dutta, P., Rajendran, K.; Roy, S.; Pramanik, K. C. and Bhattacharya, S. K.2001.Sensitivity and performance characteristics of a direct PCR with stool samples in comparison to Conventional techniques for diagnosis of shigella and entero-invasive *Escherichia coli* infection in children with acute diarrhea in calcutta, india., *J. Medical Microbiol.*, vol.50, pp.667-674.
- [62]. Sharma, M.J.; Enyenihi, G.E.; Obasi, O.L.; Solomon, I.P.and Udedibie,

A.B.I.2016.Effects of dietary Neem leaf extract on the performance of laying hens", Proceedings of 33<sup>rd</sup> Annual Conference Nigerian Society Animal Production, pp.396–8, 2016.

- [63]. Suvarna, K.S.; Christopher, L. and Bancroft, J. D. 2018. Bancroft's Theory and Practice of Histological Techniques", 8th Edition.
- [64]. Tamhane, A. and Donlop, D.2000. Statistics and data analysis from elementary to intermedi-ate. Upper Saddle Rever, USA.
- [65]. Tetsuo, A.; Kaori , M.; Chizuru, S .; Mototaka, H.;Masaru, U.; Kotaro, B.; Manao, O .; Kazuki, H .; Hiroshi, A. and Takuo, S.2011. Phylogenetic groups and cephalosporin , resistance genes of *E. coli* from diseased food – producing animals in Japan., Acta Scand.,53:53-52.
- [66]. Tonu, N.S.; Sufian, M.A.; Sarker, S., Kamal, M.M.; Rahman, M.H. and Hossain ,M.M. 2011.Pathological study on colibacillosis in chickens and detection of Escherichia coli by PCR", *Bangladesh J. Vet. Med.*, vol. 9, no.1, pp. 17-25.
- [67]. Unvera, N. and McAllister, F.2018. IL-6 family cytokines: Key inflammatory mediators as biomarkers and potential therapeutic targets., *Cytokine Growth Factor Rev.*, vol.41, pp.10-17.
- [68]. Vagad, J.L.1995. Text Book of Veterinary Pathology, Vikas publishing house Pvt.Ltd., Modern printers, Delhi.
- [69]. Wafaa, A.; Helmy, H.; Amer, M.A.and EL-Shayeb, N.2007. Biological and antimicrobial activities of aqueous extracts from neem tree (Azadirachta indica A. Juss., Meliaceae)., J. App. Sci. Res., vol. 3, pp. 1050-1055.
- [70]. World Health Organization.2017. Global Antimicrobial Resistance Surveillance System (GLASS) Report: Early Implementation 2016–2017; World Health Organization: Geneva, Switzerland.
- [71]. Yaguchi , K.; Ogitani ,T.;Osawa, R.; Kawano, M.; Kokumai, N.; Kaneshige, T.; Noro, T.; Masubuchi, K. and Shimizu , Y .2007. Virulence factors of avian pathogenic *E. coli* strains isolated from chickens with colisepticemiaee in Japan., Avian Dis., 51 (3): 656-662.

4/12/2022